

CASE REPORT

Radiofrequent electrosurgery for Upper eyelids blepharoplasty
Courtesy of Mr Mita Velimirovic, MD, Maxillofacial surgeon, Bijeljina, BiH
Device: RWSU 70

Aesthetic procedure done under local anesthesia on a 39yo female, with photo documentation before, immediately after and 20 days post-op.



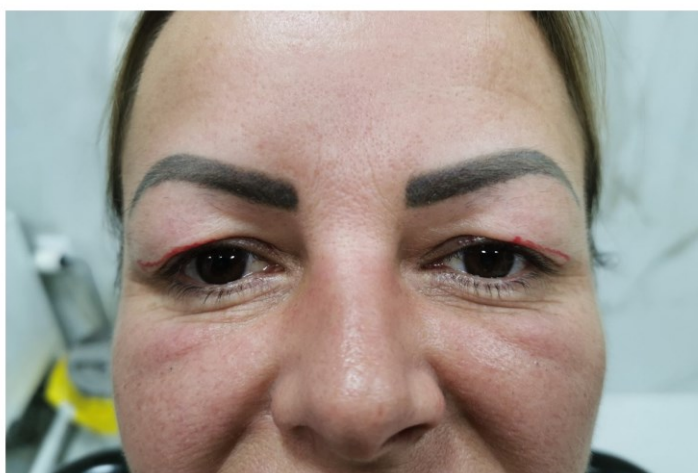

Before



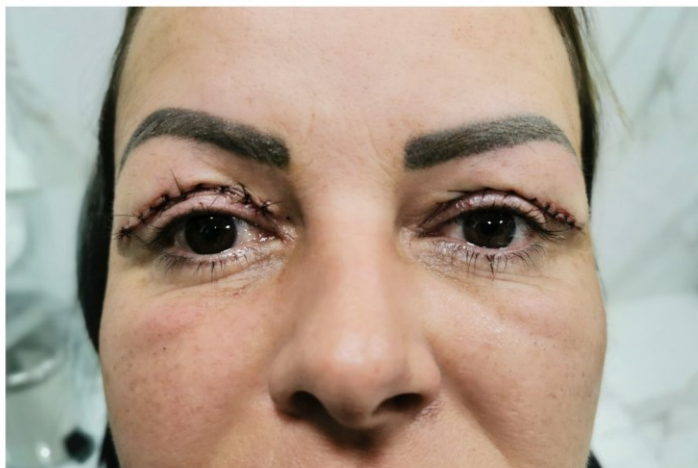

Immediately after



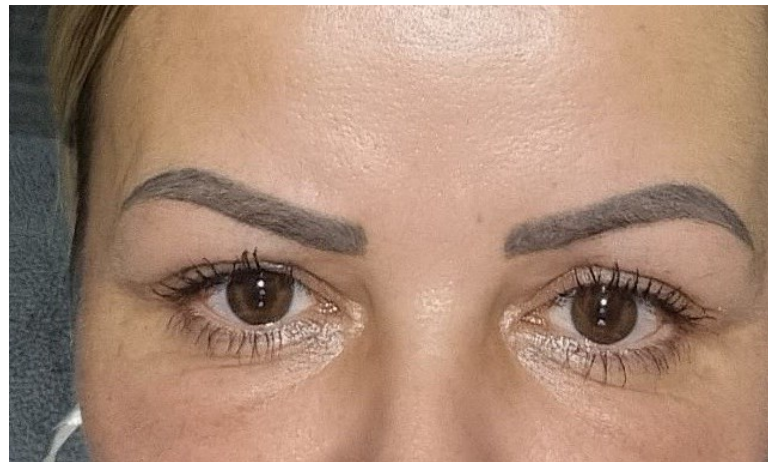

20 days post-op

Doctor's comments: It was observed that there was no swelling or haematoma after the intervention; bloodless cutting and coagulation with minimal lateral tissue damage was achieved.

Device used – RWSU 70:

